

口腔全攻略图谱



金英杰国家医学考试中心 编



目录

口腔解剖生理学.....	001
牙体牙髓病学、儿童口腔医学.....	026
牙周病学.....	034
口腔黏膜病学.....	041
口腔颌面外科学.....	048
口腔修复学.....	062
口腔颌面影像诊断学.....	076

口腔解剖生理学



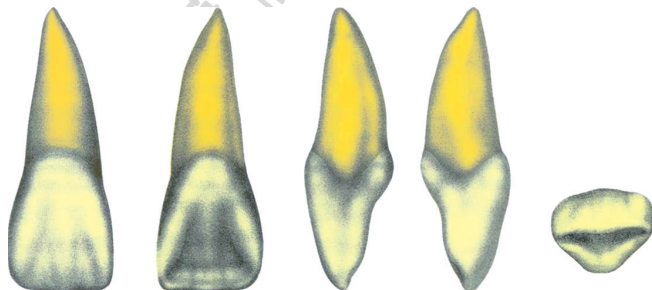

唇面 舌面 近远中面 切缘

上颌中切牙



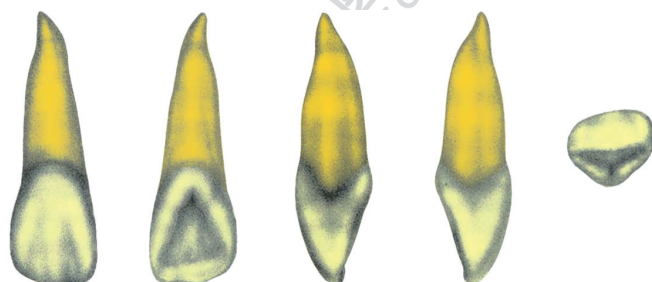

唇面 舌面 近中面 远中面 切缘

上颌侧切牙



唇面 舌面 近中面 远中面 切缘

下颌中切牙

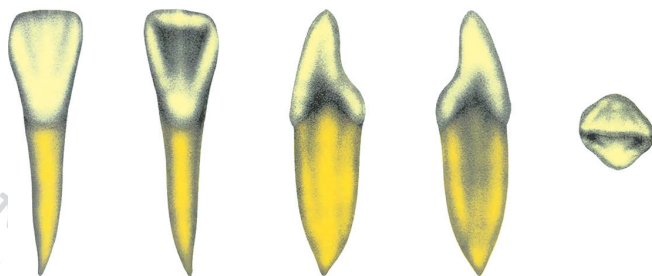

唇面 舌面 近中面 远中面 切缘

下颌侧切牙



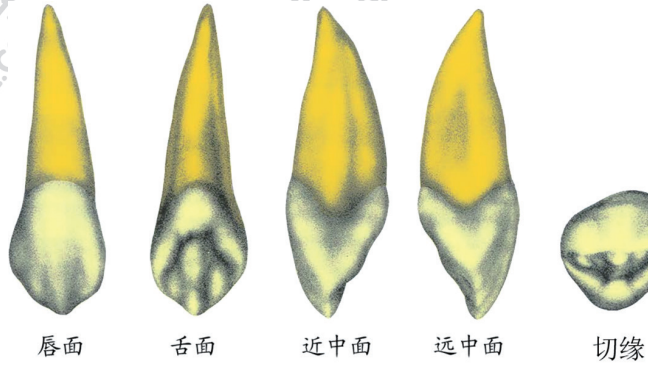

上颌尖牙



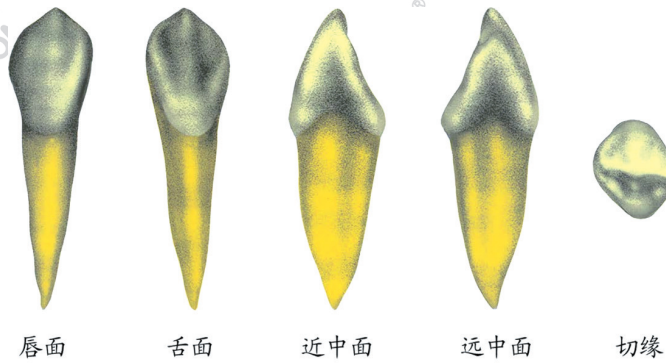

下颌尖牙



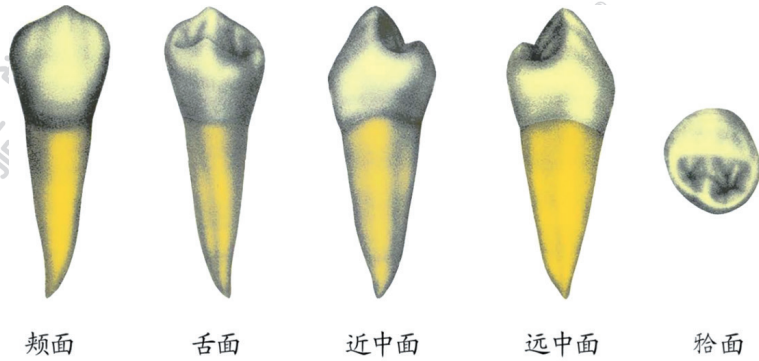

下颌第一前磨牙



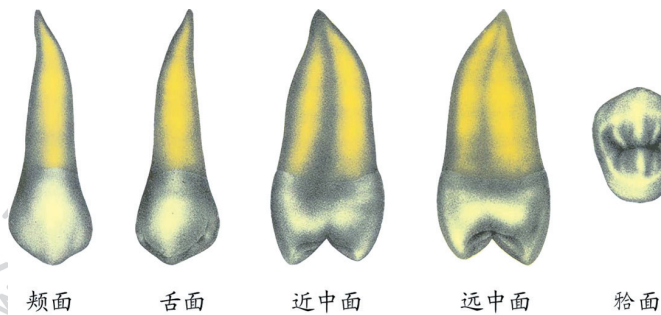

上颌第二前磨牙



颊面



舌面



近中面



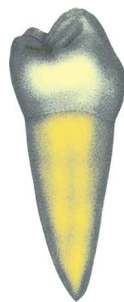

远中面

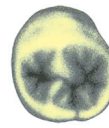

𪗗面

下颌第二前磨牙



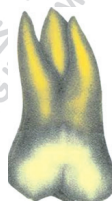

颊面



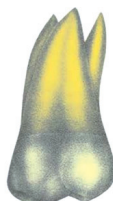

舌面



近中面



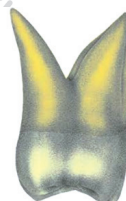

远中面

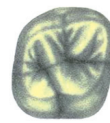

𪗗面

上颌第一磨牙



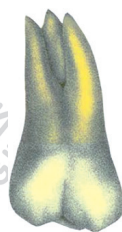

颊面



舌面



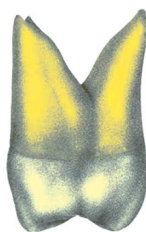

近中面



远中面



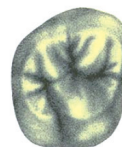

𪗗面

上颌第二磨牙



颊面



舌面



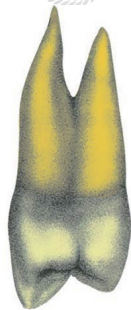

近中面

远中面



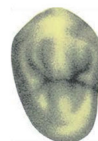

𪗗面

上颌第一前磨牙



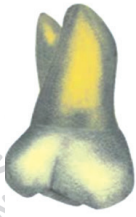

颊面



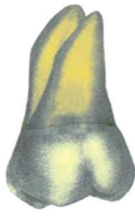

舌面



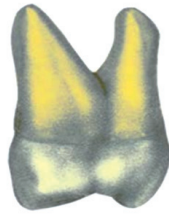

近中面



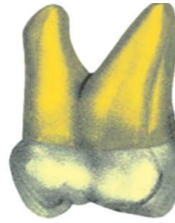

远中面



𪗗面

上颌第三磨牙



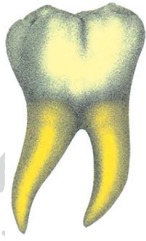

颊面



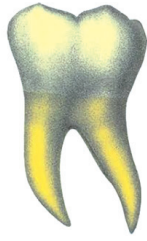

舌面



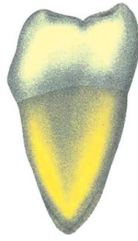

近中面



远中面



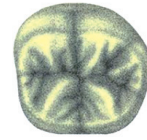

𪗗面

下颌第一磨牙



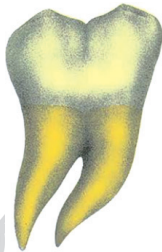

颊面



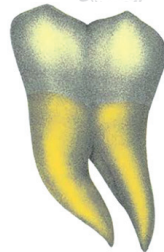

舌面



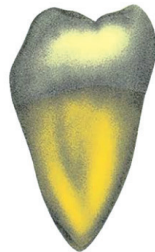

近中面



远中面



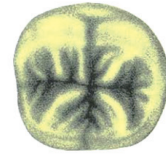

𪗗面

下颌第二磨牙



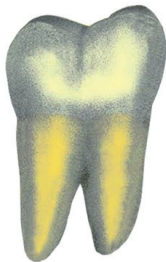

颊面



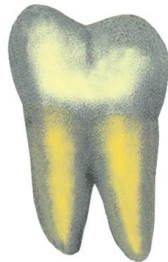

舌面



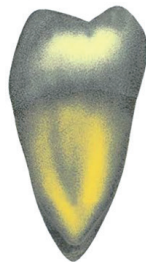

近中面

远中面

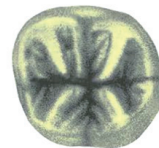

𪗗面

下颌第三磨牙



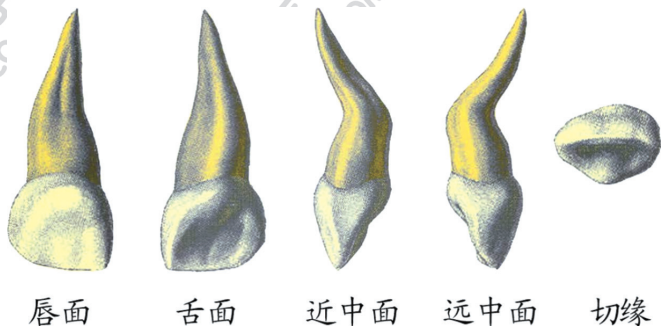

上颌乳中切牙



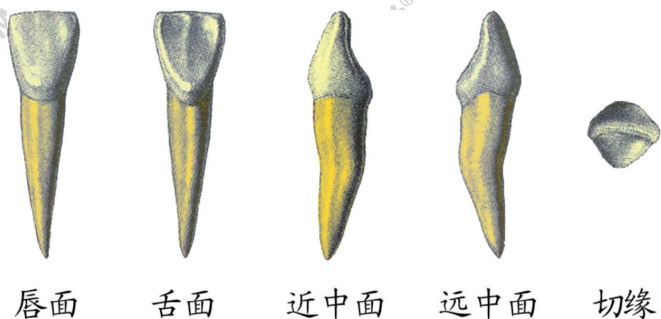

下颌乳中切牙



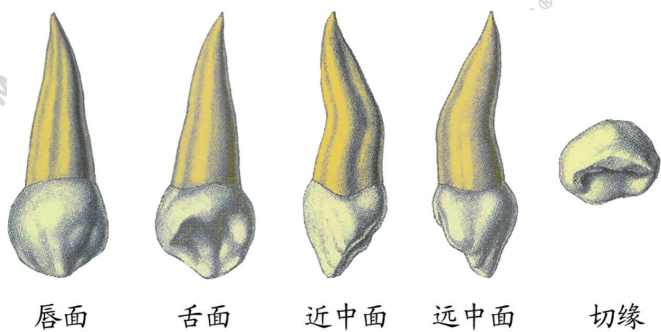

上颌乳尖牙



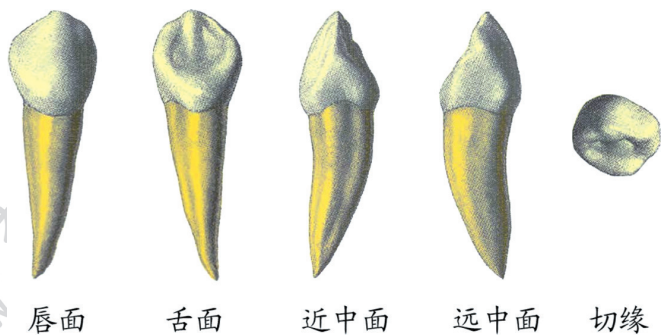

下颌乳尖牙



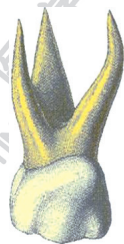

颊面



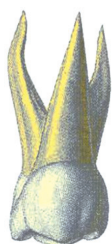

舌面



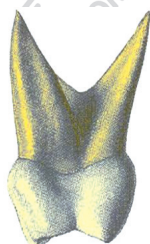

近中面



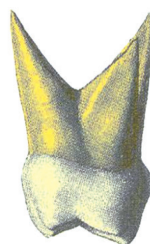

远中面



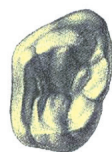

𪗗面

上颌第一乳磨牙



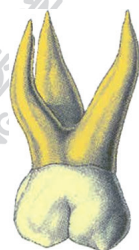

颊面



舌面



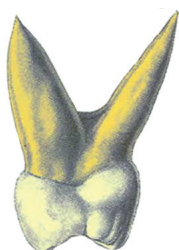

近中面



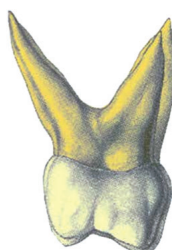

远中面



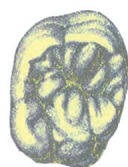

𪗗面

上颌第二乳磨牙



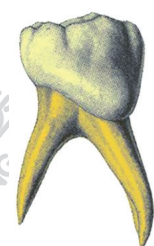

颊面



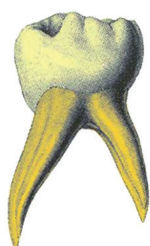

舌面



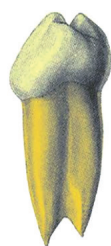

近中面



远中面



𪗗面

下颌第一乳磨牙



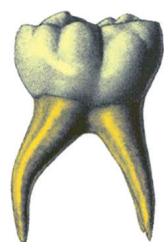

颊面



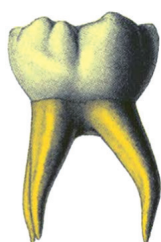

舌面



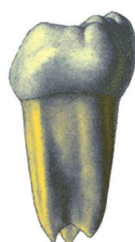

近中面

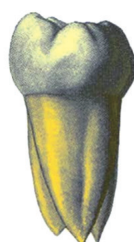

远中面

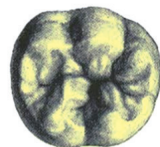

𪗗面

下颌第二乳磨牙



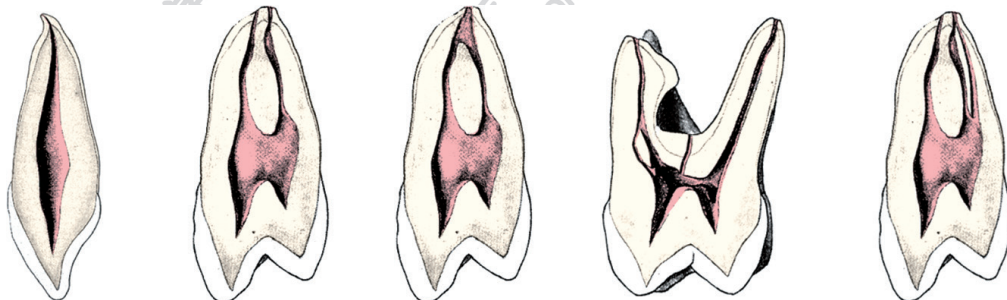

(1)单管型 (2)(3) 双管型 (4) 副根管及单双混合型 (5) 三管型

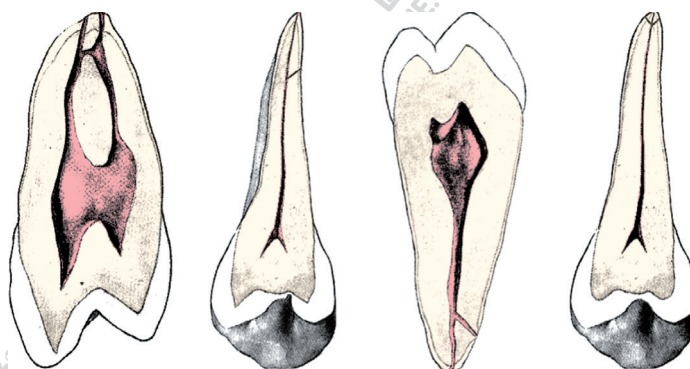

(1) 管间侧支 (2)(3) 根管侧支 (4) 根尖分歧

金英杰医学
WWW.JINYINGJIE.COM

金英杰医学
WWW.JINYINGJIE.COM

金英杰医学
WWW.JINYINGJIE.COM



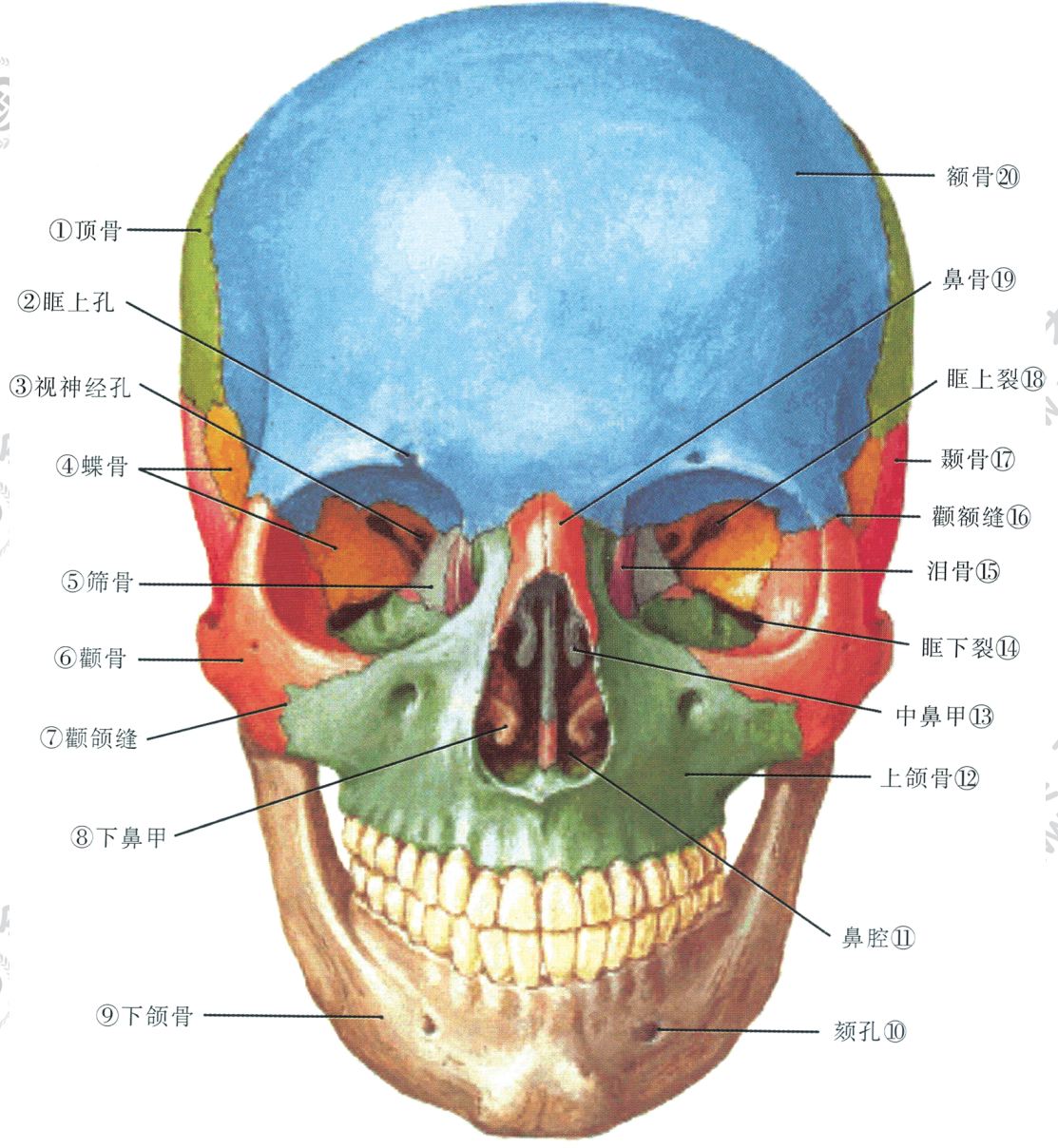

颅面骨骼前面观

金英杰
WWW.JINYINGJIE.COM

金英杰
WWW.JINYINGJIE.COM



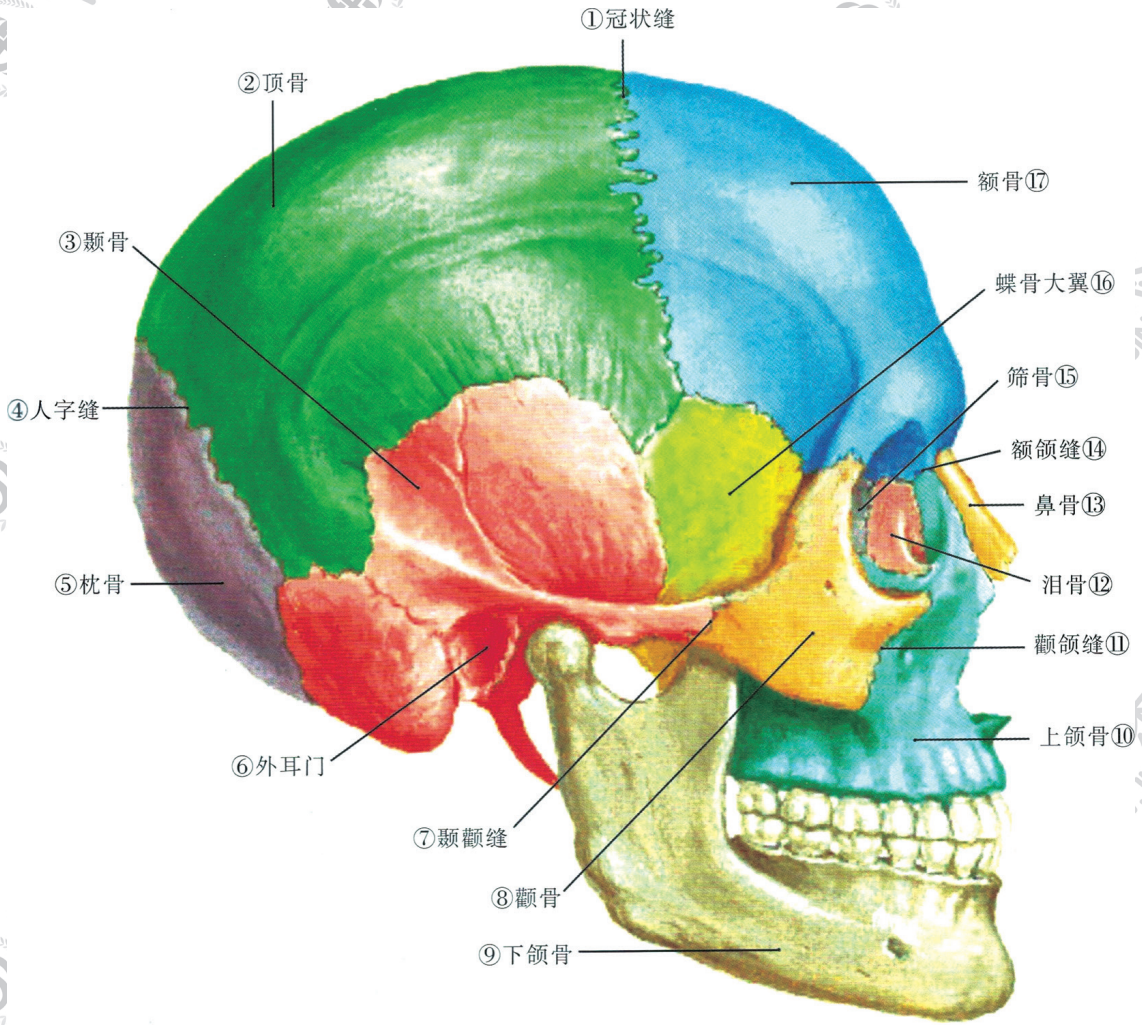

颅面骨骼外侧面观



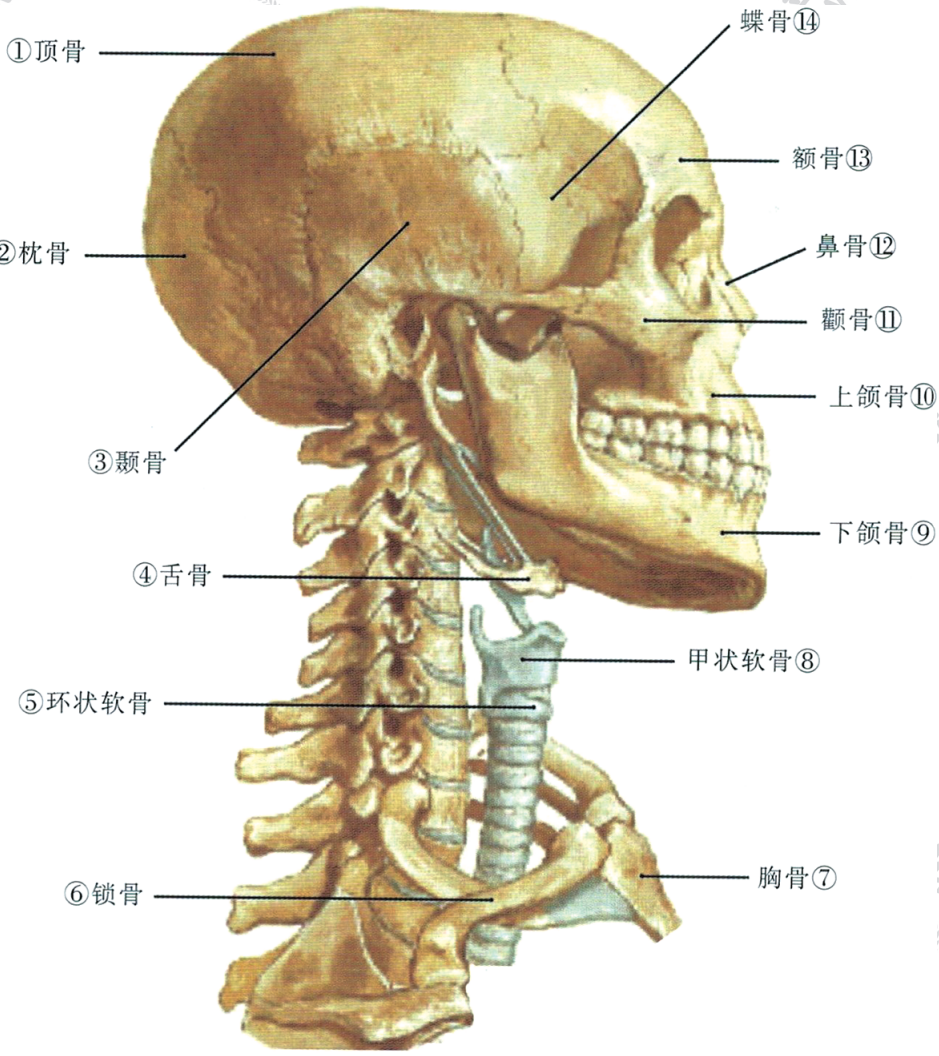

头颈部骨骼外侧面观



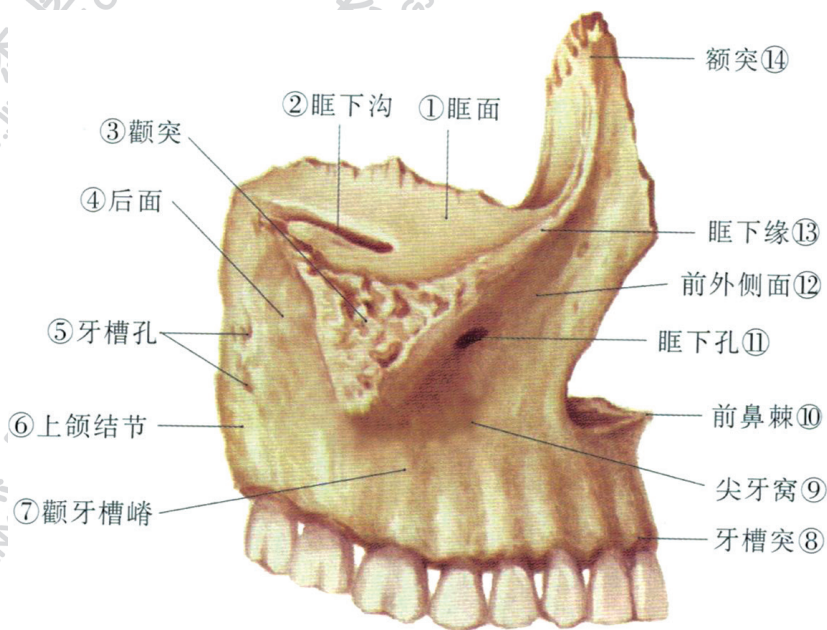

上颌骨外侧面观



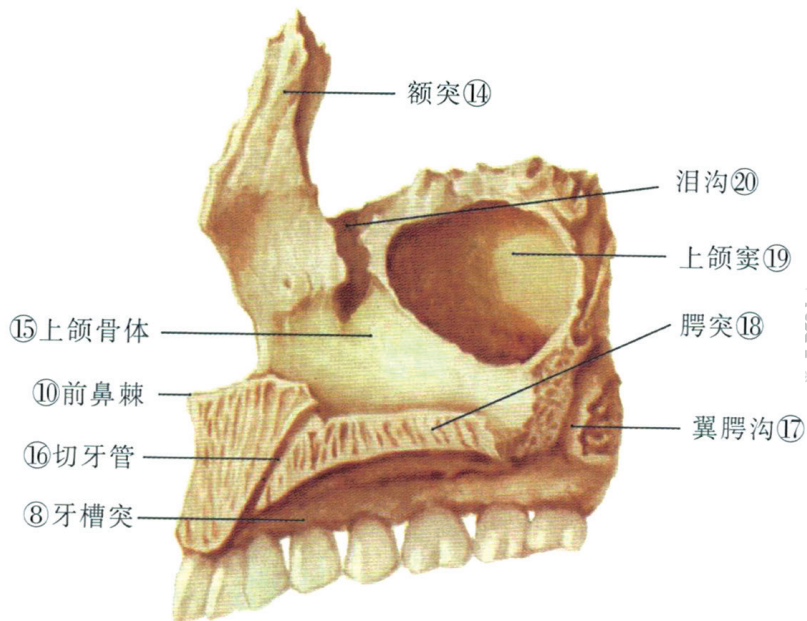

上颌骨内侧面观



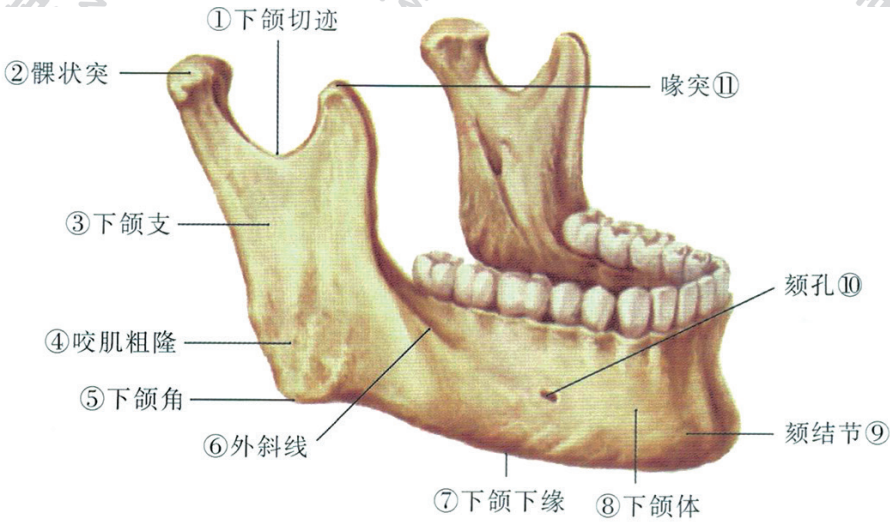

下颌骨外侧面观



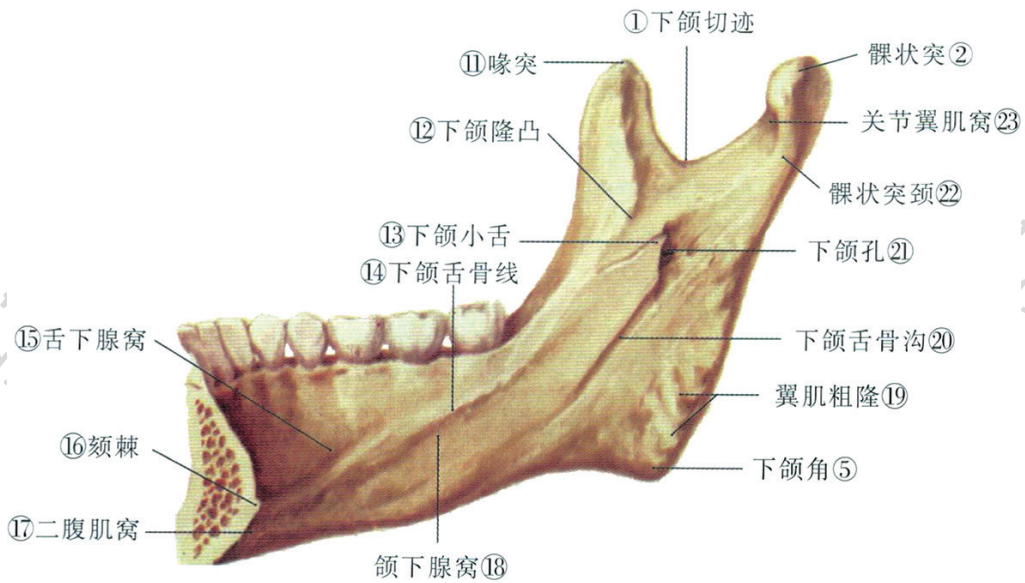

下颌骨内侧面观



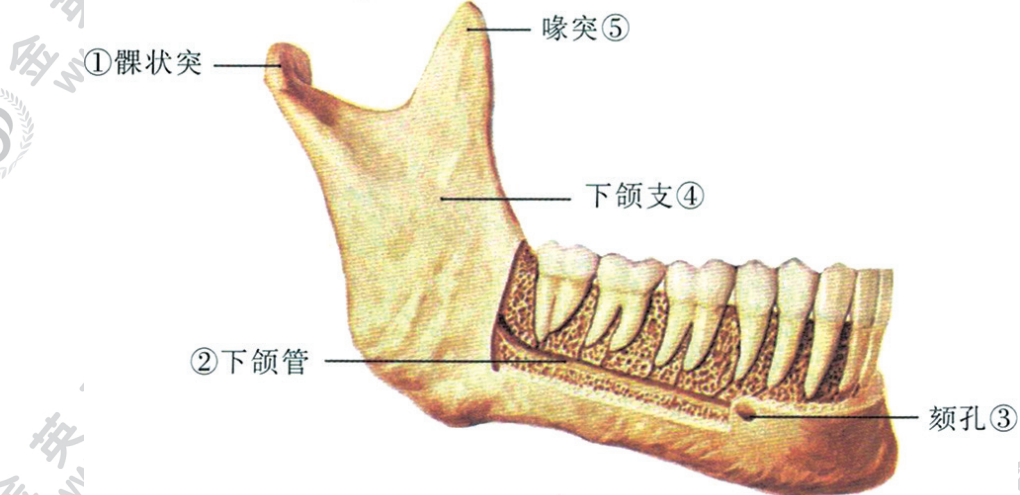

下颌管与下颌牙根的关系外侧面观



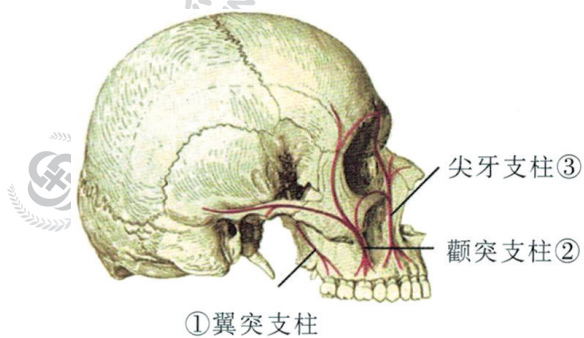

颌面骨的支柱结构外侧面观



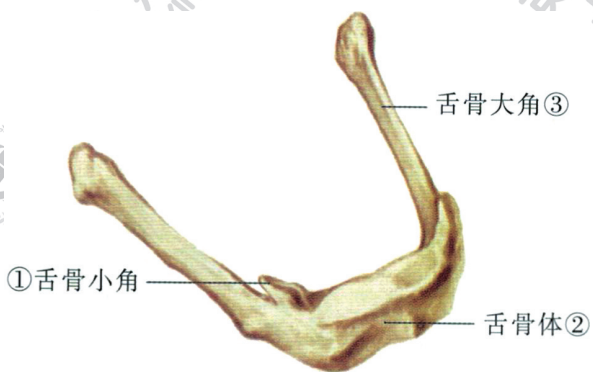

舌骨前外侧面观



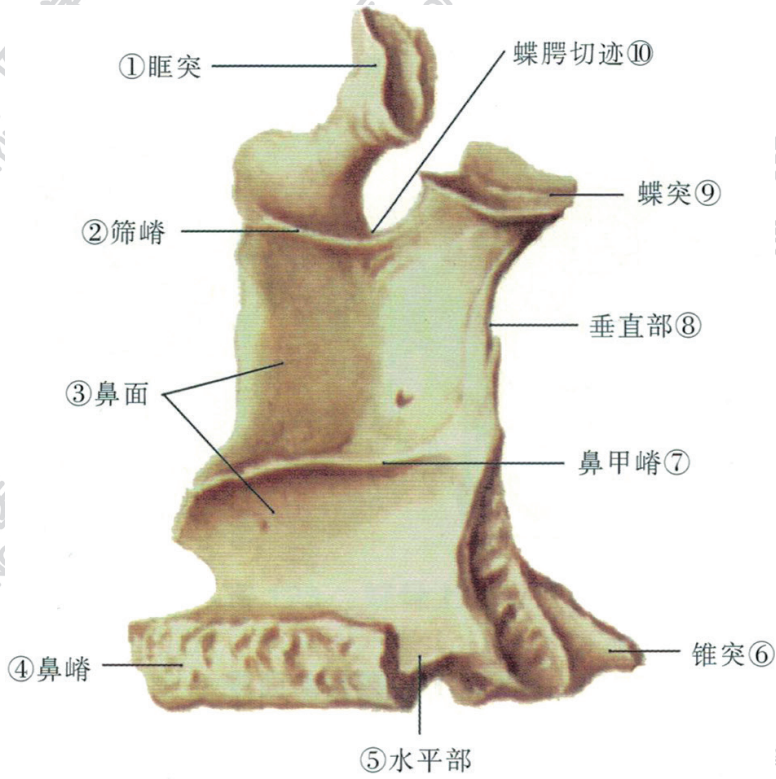

腭骨内侧面观



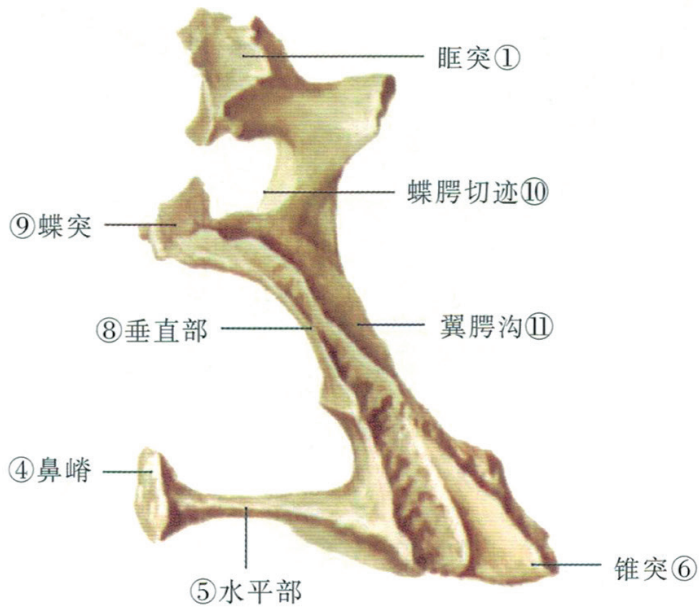

腭骨后面观



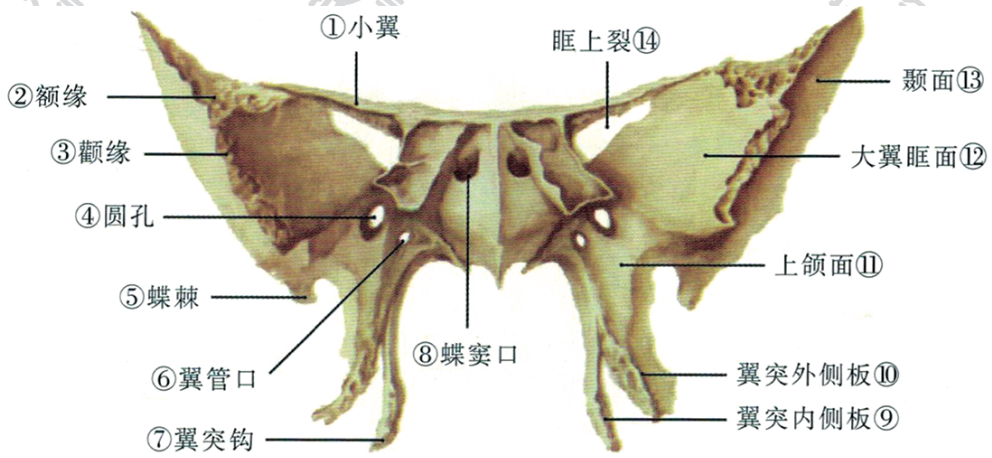

蝶骨前面观



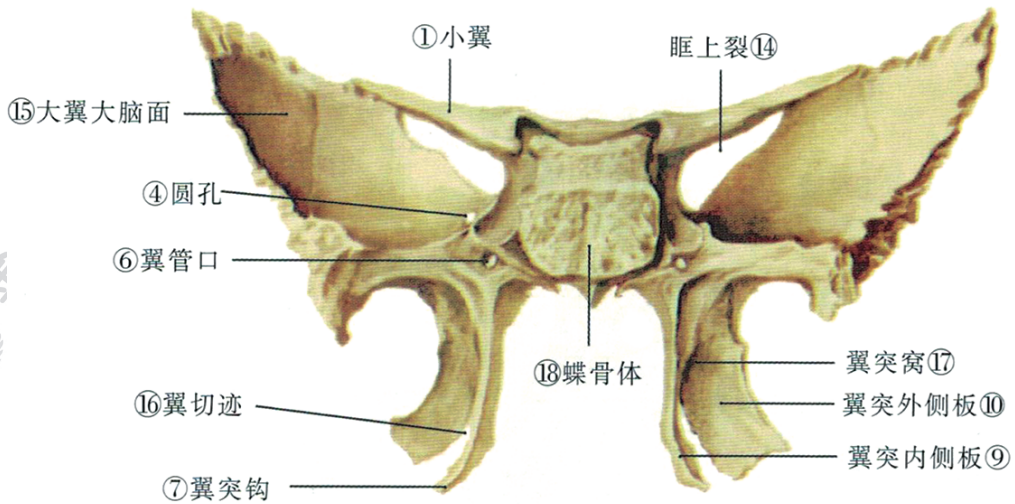

蝶骨后面观



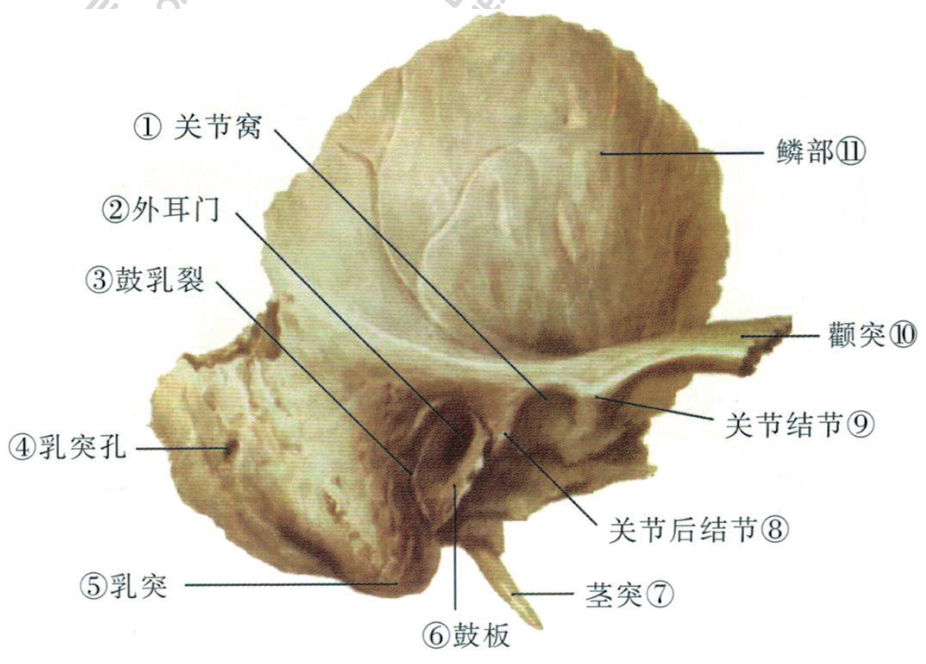

颞骨外侧面观



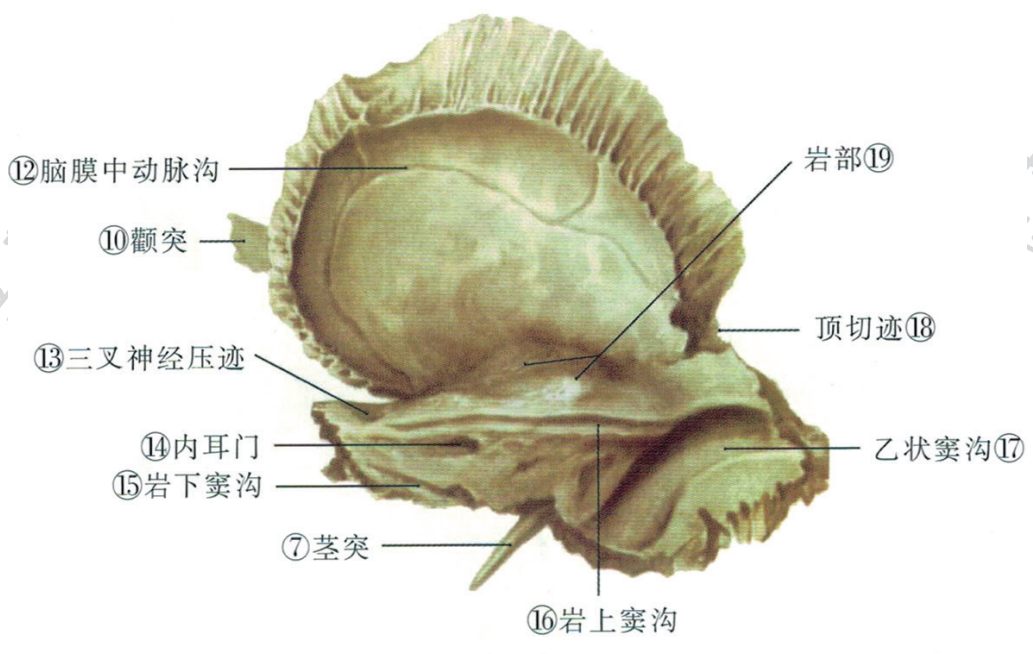

颞骨内侧面观



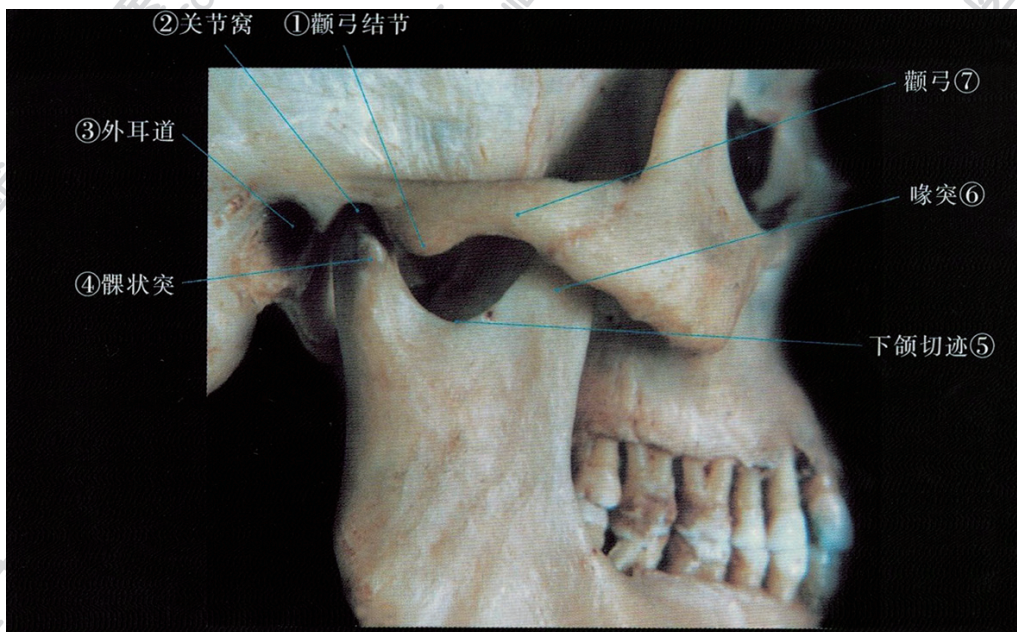

颞下颌关节骨性结构



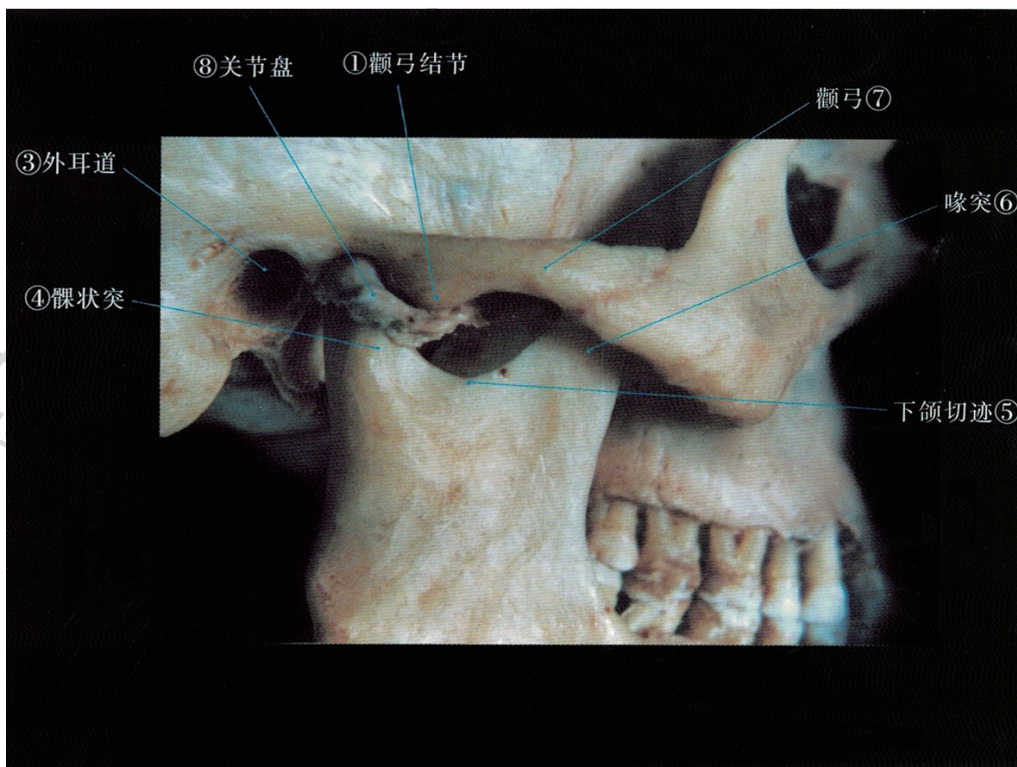

颞下颌关节结构关系



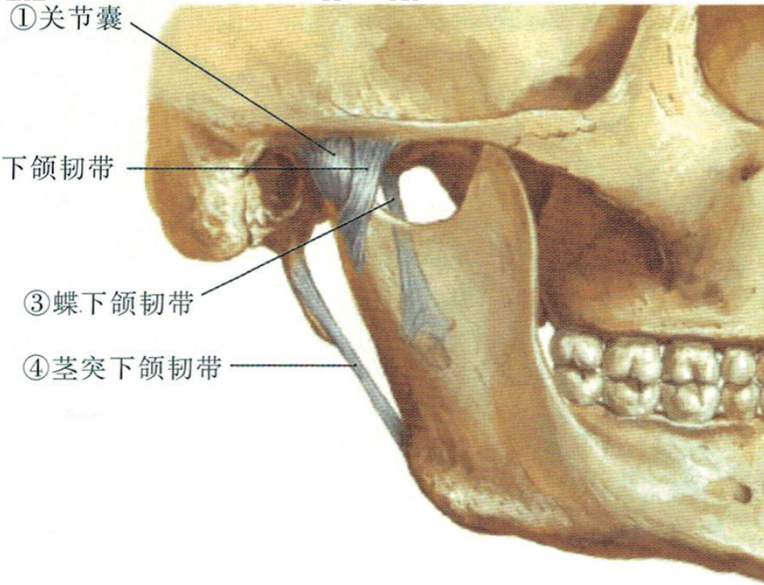

颞下颌关节外侧面观

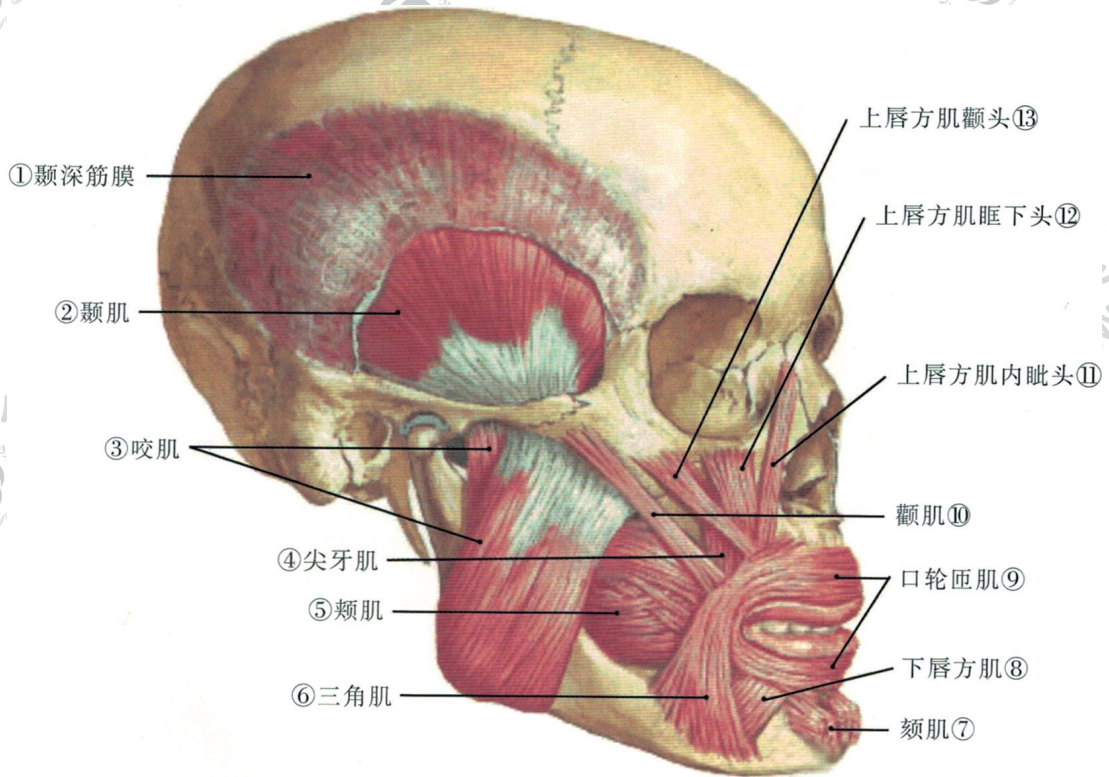

面部肌肉外侧面观

金英杰医学
WWW.JINYINGJIE.COM

金英杰医学
WWW.JINYINGJIE.COM

金英杰医学
WWW.JINYINGJIE.COM



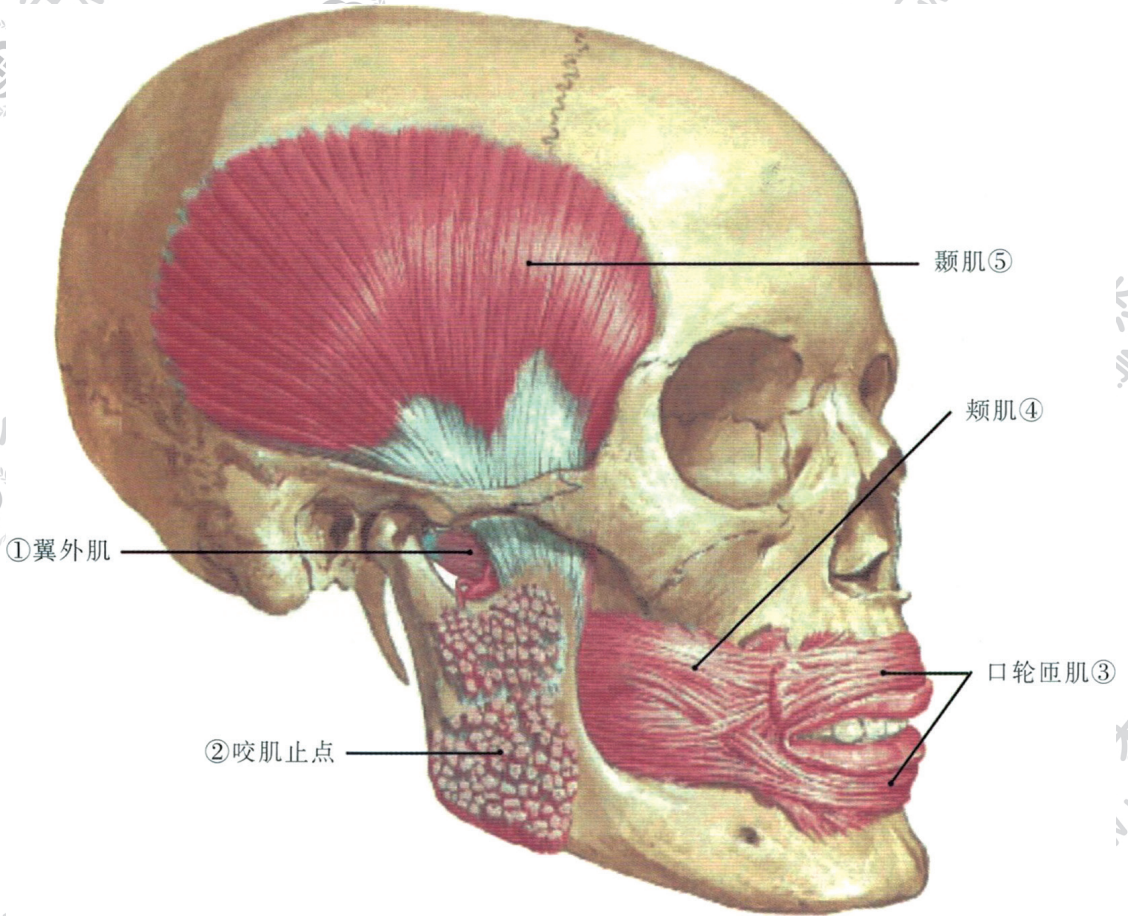

面部肌肉外侧面观

金英杰医学
WWW.JINYINGJIE.COM

金英杰医学
WWW.JINYINGJIE.COM



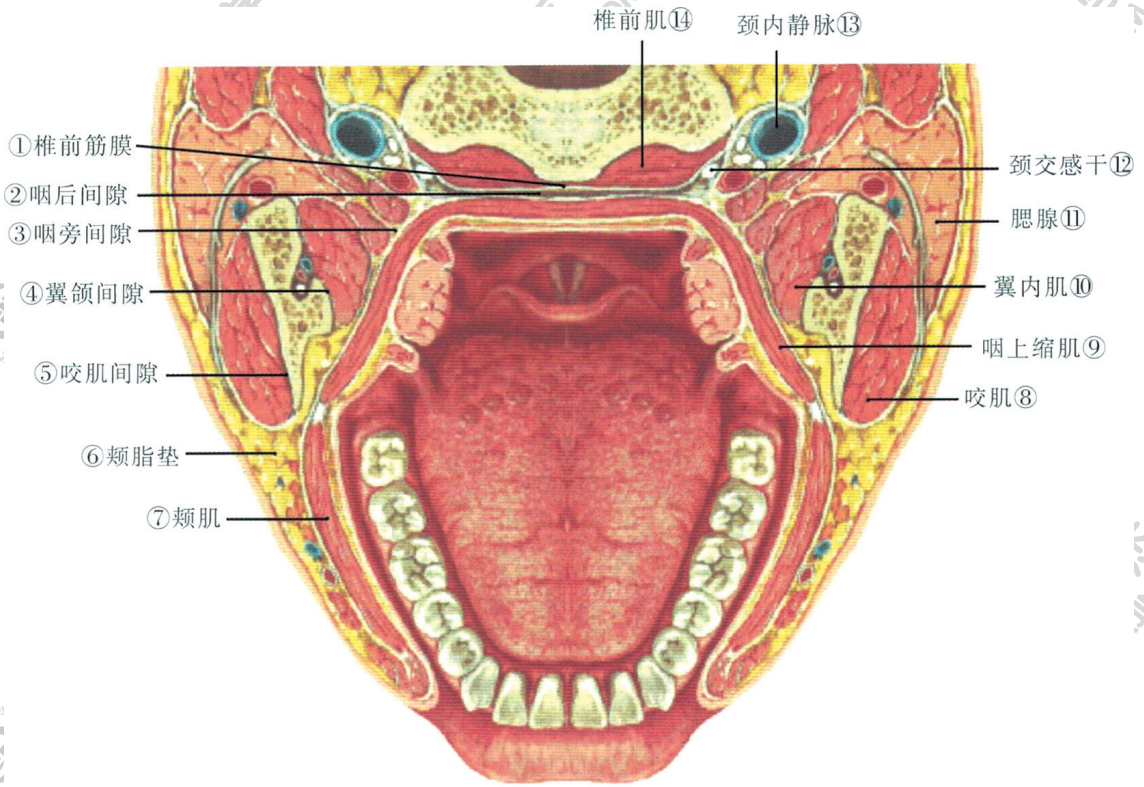

颌周蜂窝组织间隙水平切面观



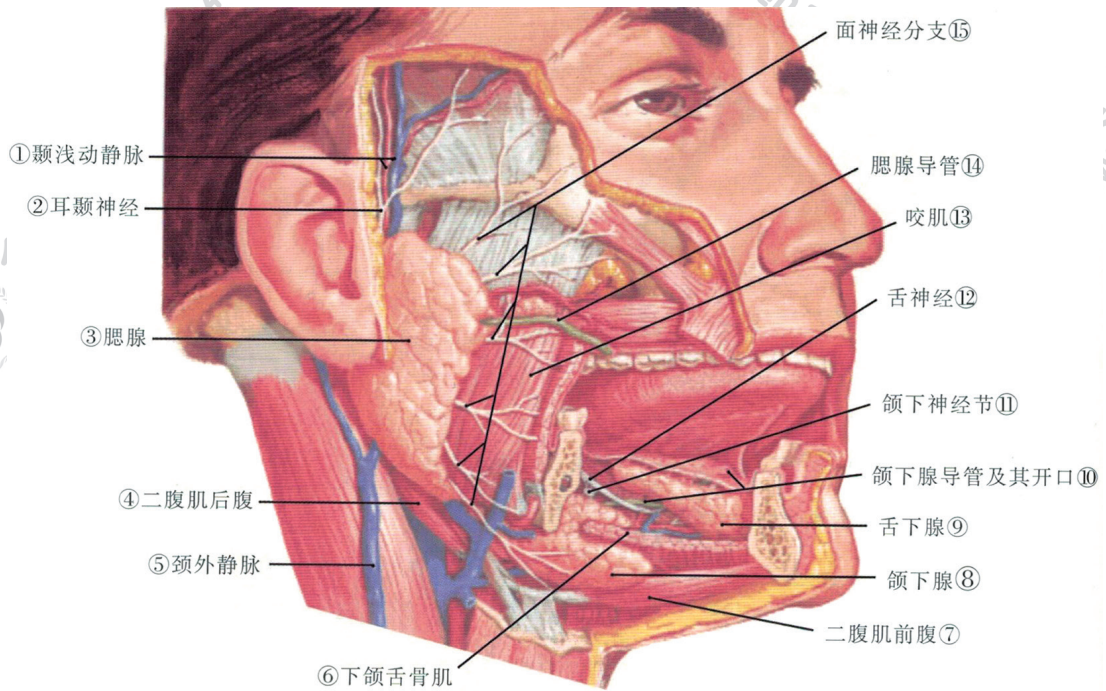

三大唾液腺外侧观



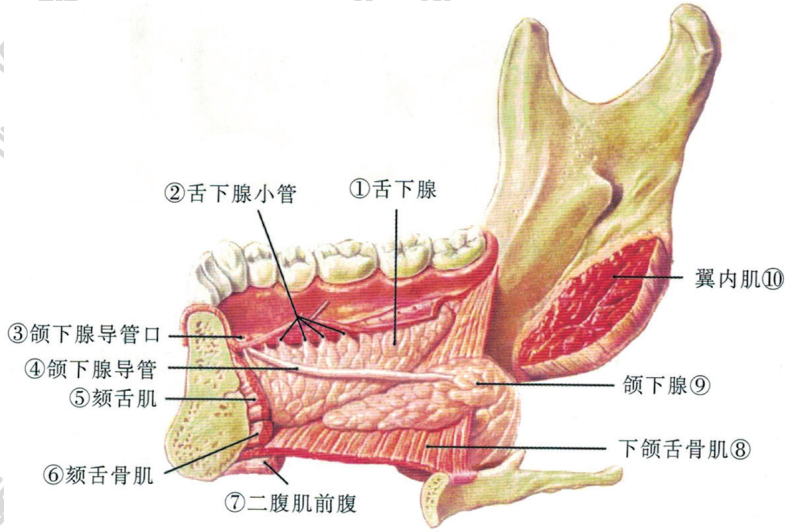

颌下腺及舌下腺内侧面观



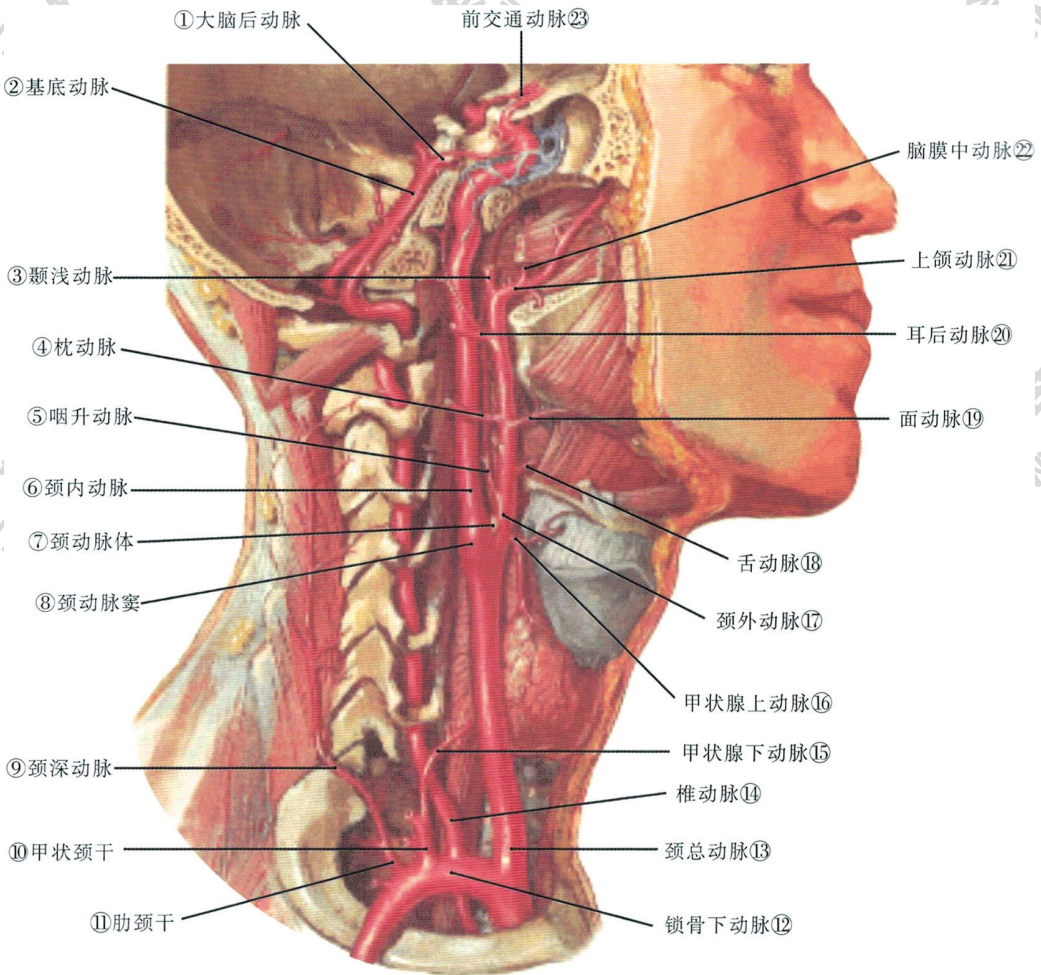

颈总动脉及锁骨下动脉的主要分支



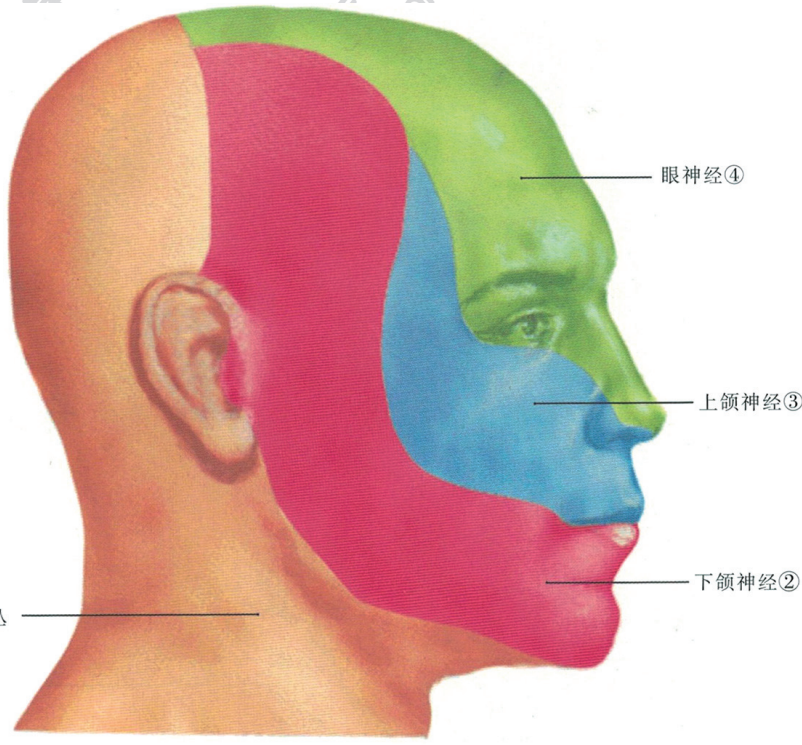

颌面颈部皮肤感觉神经分布示意图



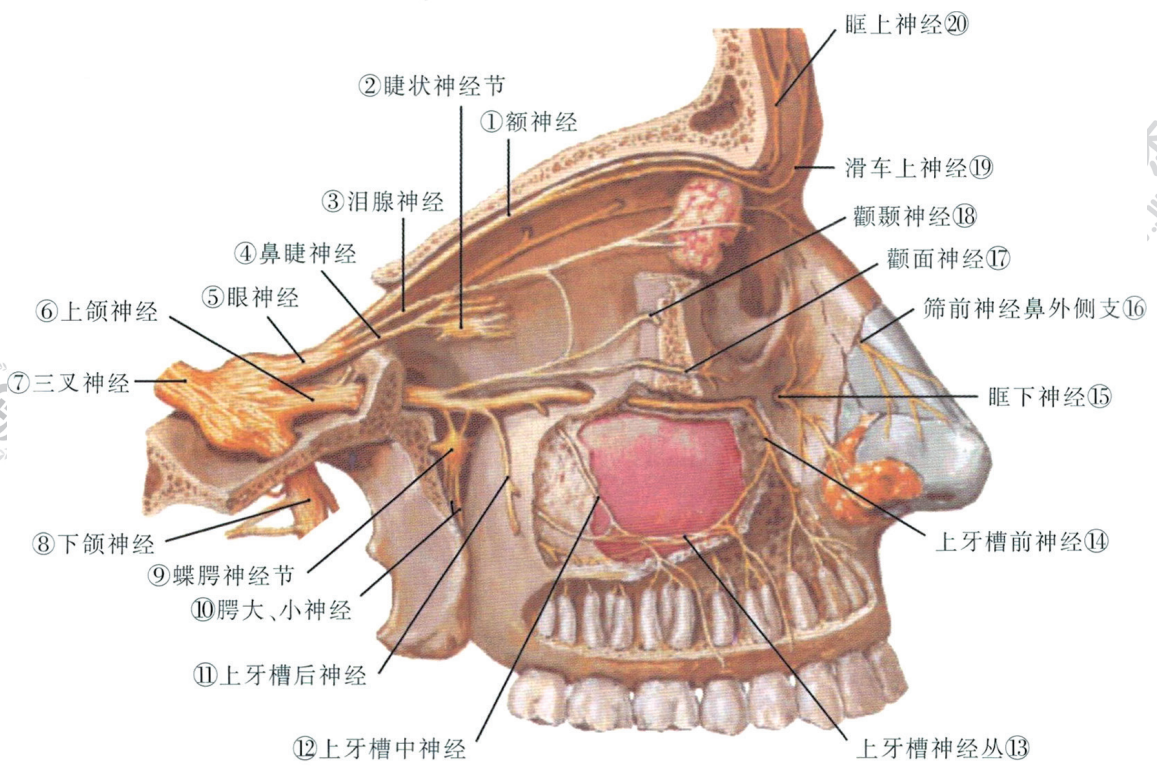

眼神经及上颌神经外侧面观



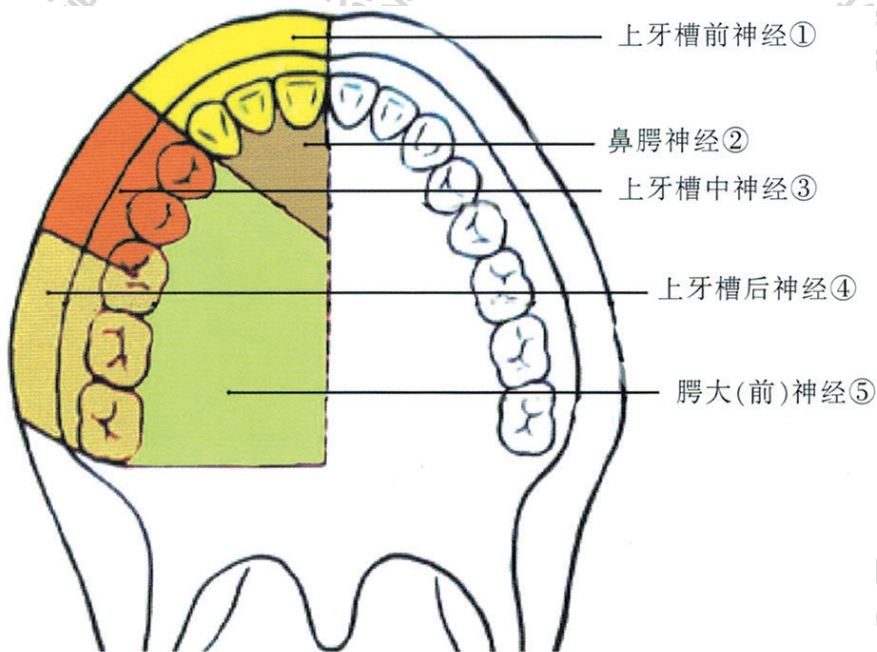

上 颌



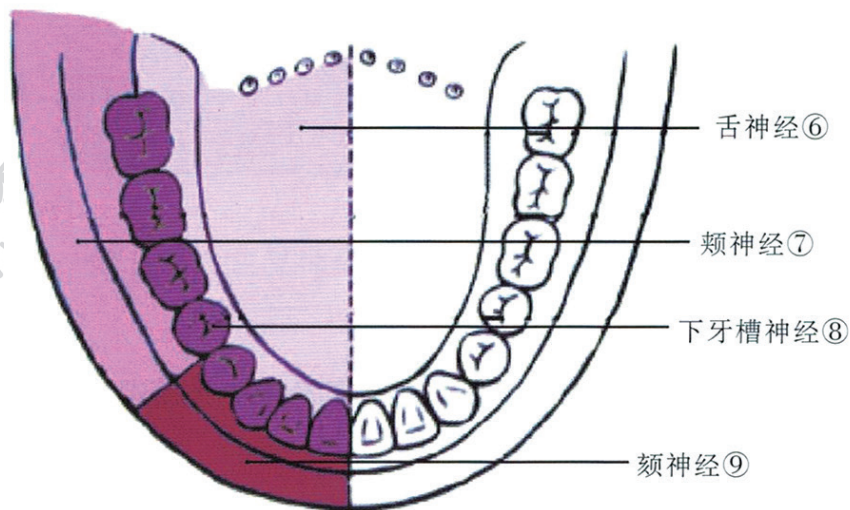

下 颌

上下颌神经在口腔的分布

①面神经颞面干

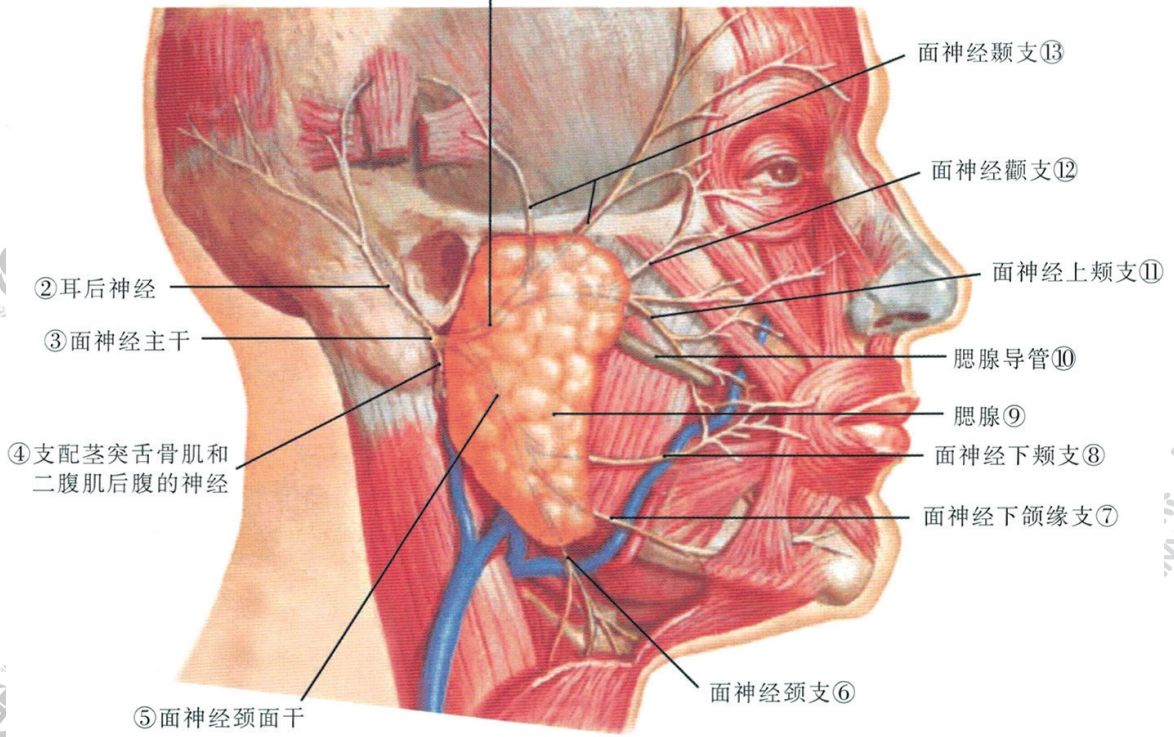

面神经分支及其与腮腺的关系

金英杰医学 WWW.JINYINGJIE.COM

金英杰医学 WWW.JINYINGJIE.COM

金英杰医学 WWW.JINYINGJIE.COM



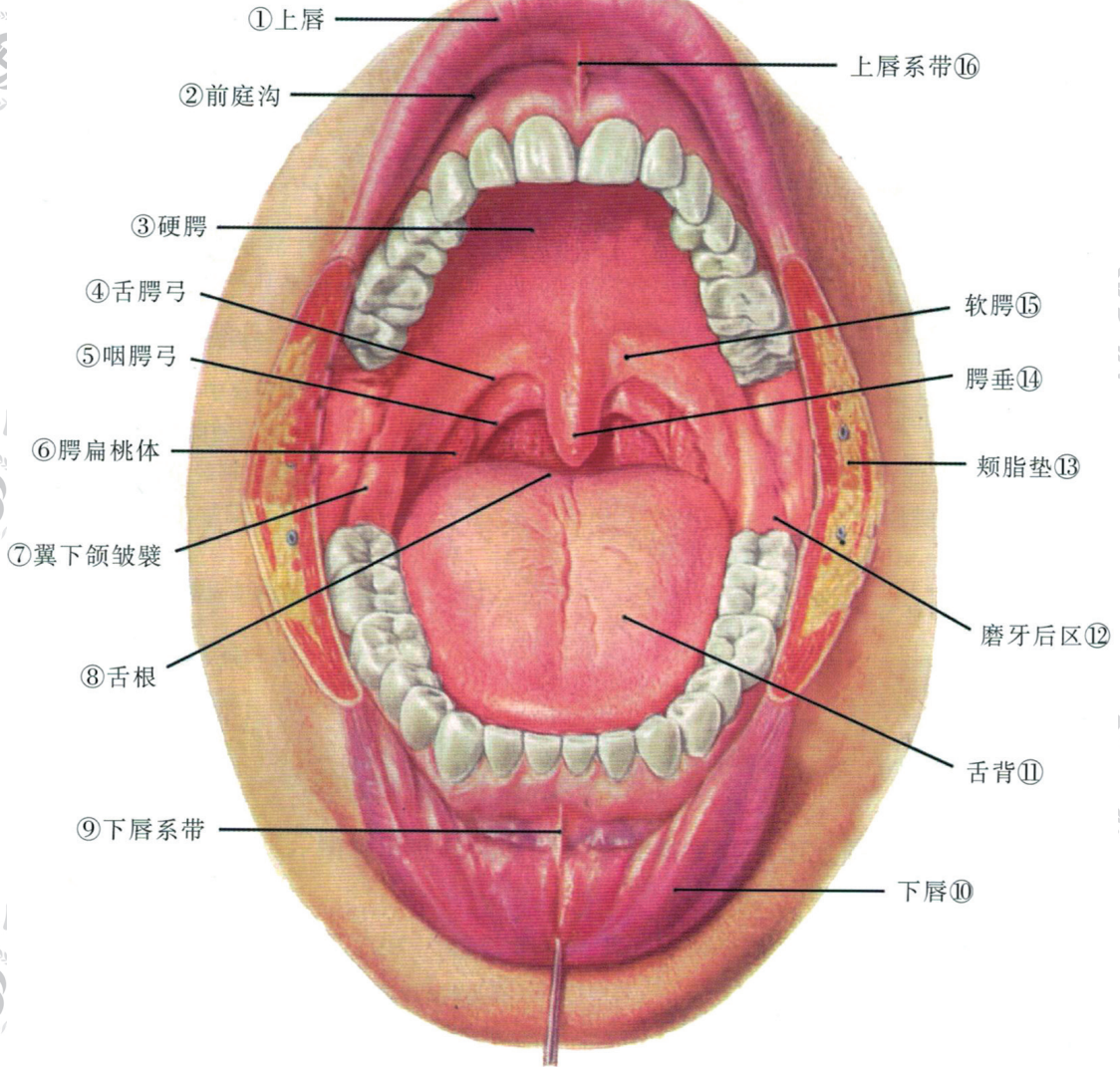

口腔前面观

口腔

金英杰医学 WWW.JINYINGJIE.COM

金英杰医学 WWW.JINYINGJIE.COM

金英杰医学
WWW.JINYINGJIE.COM

金英杰医学
WWW.JINYINGJIE.COM

金英杰医学
WWW.JINYINGJIE.COM



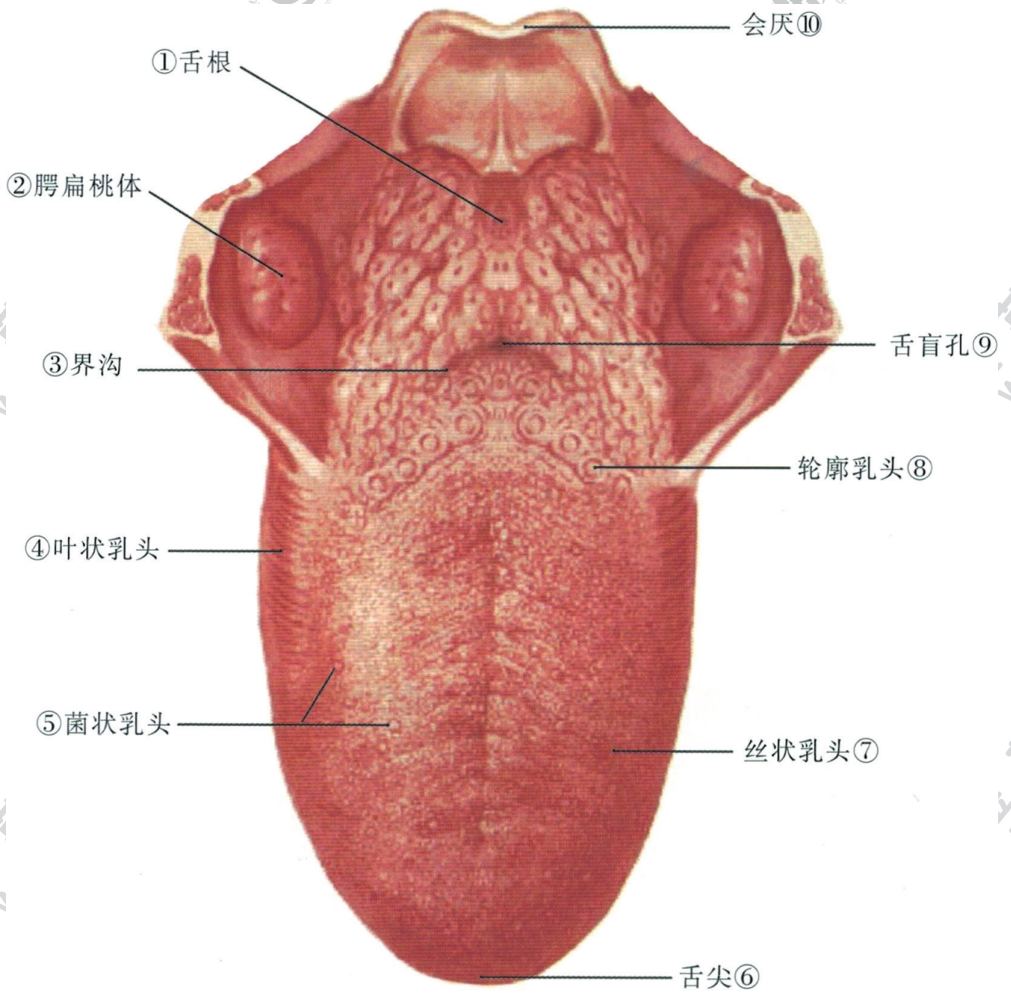

舌背上面观

金英杰医学
WWW.JINYINGJIE.COM

金英杰医学
WWW.JINYINGJIE.COM